

GUMMAS GUMMAS

Rakesh Bharti

AAHIVS (American Academy of HIV Medicine), BDC Research Center, 27-D,
Sant Avenue, The Mall, Amritsar, Punjab, 143001, India.
email-rakesh.bharti1@gmail.com

N Dermatol Online. 2011; 2(3): 153

Date of submission: 13.02.2011 / acceptance: 22.02.2011
Conflicts of interest: None

Secondary syphilis has become a rare entity after the advent of Penicillin, but with the arrival of HIV on scene cases can be seen again.

Here is a young newly wed who presented with these lesions, syphilis was confirmed by VDRL and TPHA (positive in high dilutions). Thanks to Penicillin, after only three weeks of Benzathine Penicillin 2.4 mega units every week, after test dose with C-Pen, the lesions disappeared.



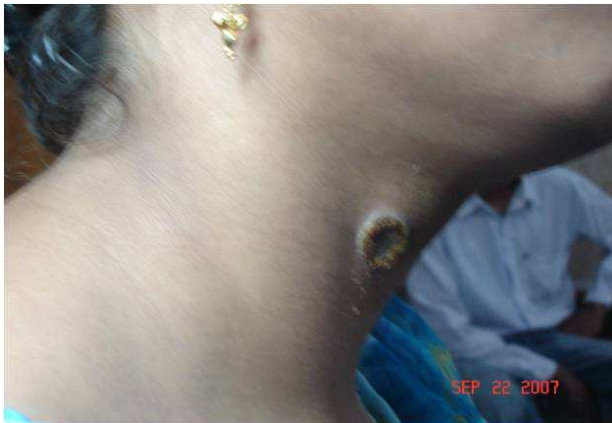

Figure 1. Gumma



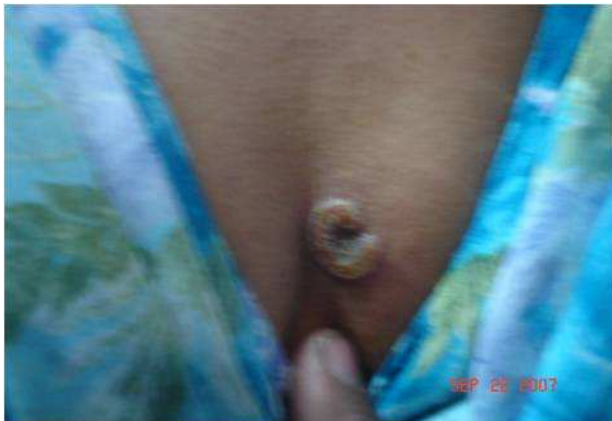

Figure 2. Gumma



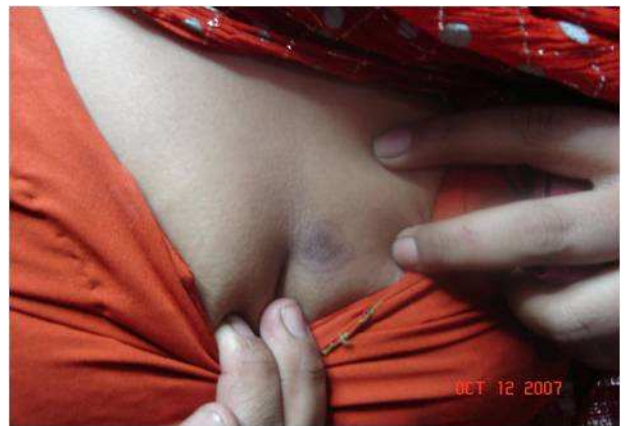

Figure 3. Gumma-after treatment



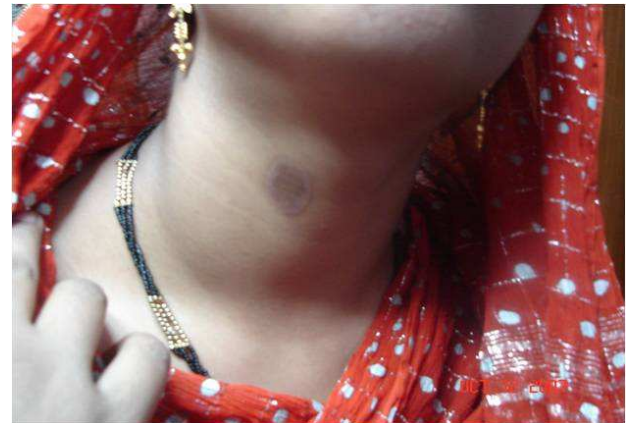

Figure 4. Gumma-after treatment