

## GIANT CYLINDROMA GIGANTYCZNY CYLINDROMA

Cesar Bimbi

*Brazilian Society of Dermatology*

**Corresponding author:** Dr. Cesar Bimbi    [cbimbi@terra.com.br](mailto:cbimbi@terra.com.br)

Our Dermatol Online. 2011; 2(4): 229

Date of submission: 17.05.2011 / acceptance: 24.05.2011

Conflicts of interest: None

Male, age 73

Multiple telangiectatic skin coloured nodules coalescents on the scalp forming a giant mass and the patient refers slow increase in size with the passage of time.



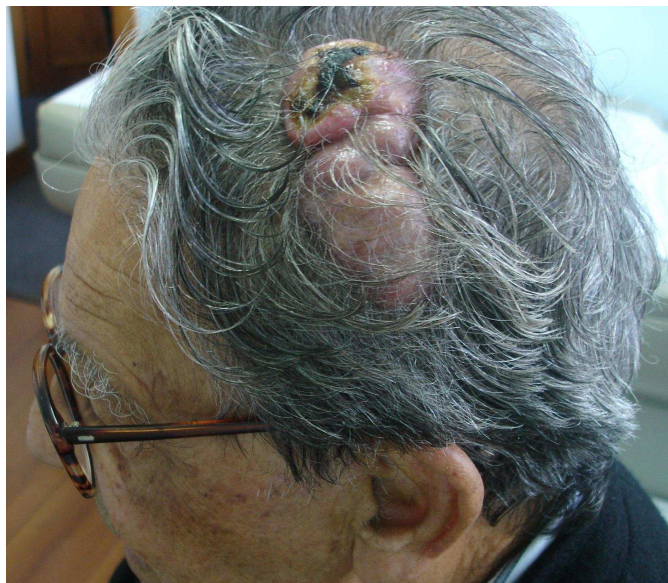

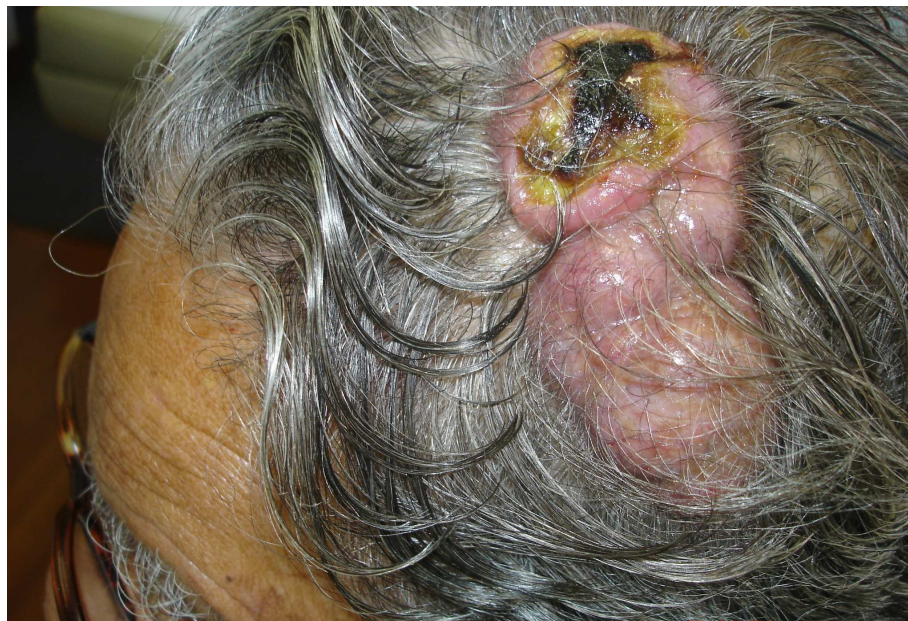

**Figure 1, 2. Giant cylindroma**